# The Use of Particulate Hydroxyapatite and Plaster of Paris in Aesthetic and Reconstructive Surgery

Nicholas G. Georgiade, D.D.S., M.D.,<sup>1</sup> Jacob Hanker, Ph.D.,<sup>2</sup> Gregory Ruff, M.D.,<sup>1</sup> and Scott Levin, M.D.<sup>1</sup>

Durham and Chapel Hill, North Carolina, USA

**Abstract.** The authors describe their early investigative results of using a mixture of hydroxyapatite (HA) and plaster of Paris (PP) in skull and frontal sinus defects in a large series of cats. Histologically, bone was found to form and infiltrate the HA-PP implant over a period of months, with gradual resorption of the plaster in 6-8 weeks. Clinically, the HA-PP combination has been used in 24 patients over the past seven years for various skull, zygomatic, and mandibular defects.

Key words: Hydroxyapatite—Plaster of Paris—Synthetic bone substitute

The search for a suitable material to replace autogenous bone for certain reconstructive and aesthetic procedures has led us to consider the use of hydroxyapatite (HA). This material is a suitable substitute since it exhibits the strength characteristic of bone, an ability to mimic bone, ingrowth of fibroblasts and osteocytes [17], and finally bone formation. Many authors [2, 4, 9–13, 18–21, 23, 24, 27–29, 31] have described the use of HA.

HA in block form must be contoured exactly to fill the defect. The particulate form of HA was considered to be more desirable for applications in the facial skeleton. However, the particles migrate if no filler, e.g., blood or serum, is used. In order to limit particle migration and provide stability during the period of bony ingrowth, one of us (J.H.) suggested combining HA with plaster of Paris (PP). Plaster of Paris has been used to fill bony defects for almost 100 years. It was first used in the Trendelenburg Clinic in Bonn by Dreesman in 1892 [8]. Extensive clinical and investigative work has confirmed that PP is safe and gradually resorbed over a few weeks.

Following our early clinical success using the HA-PP combination for bilateral mandibular contouring, an experimental laboratory investigation was conducted jointly with our neurosurgical colleagues [17]. Cats were chosen for the experiment because of the presence of frontal sinuses in a reasonably sized animal. There were two groups of 30 cats each. Following suitable anesthesia, hair shaving, and skin preparation, the periosteum over the left frontal sinus was removed. A trephine hole, 1.2 cm in diameter, was placed in the right parietal region, the left frontal sinus was unroofed, and the mucosa was removed. The defects in one group were filled with a mixture of 3 g of 18-40-mesh dense sintered ceramic hydroxylapatite [Alveograf brand of durapatite (supplied by Sterling-Winthrop Research Institute, Rensselaer, NY)], 1.5 g of medicalgrade calcium sulfate hemihydrate (plaster of Paris) (supplied by USG Corp., Chicago, IL) containing 0.85% K<sub>2</sub>SO<sub>4</sub>, and 0.5 mL of sterile water. The defects of the second group were filled with a mixture of 3 g of porous hydroxylapatite particles with a particle diameter of about 425–1000  $\mu$ m and a pore diameter of approximately 200 µm [Interpore 200\* biomatrix granules (Interpore International, Irvine, CA)]; 1.5 g of plaster of Paris powder with 0.85%  $K_2SO_4$ , and 1.2 mL of sterile water. These compounds were easily mixed and readily molded to fill the defects created.

The cats in both groups were sacrificed at regular intervals over a 12-month period. At the time of sacrifice the implanted defects in the skull were well

<sup>&</sup>lt;sup>1</sup> From the Division of Plastic, Maxillofacial and Reconstructive Surgery, Duke University Medical Center and Durham V.A. Medical Center

<sup>&</sup>lt;sup>2</sup> From the University of North Carolina School of Dentistry

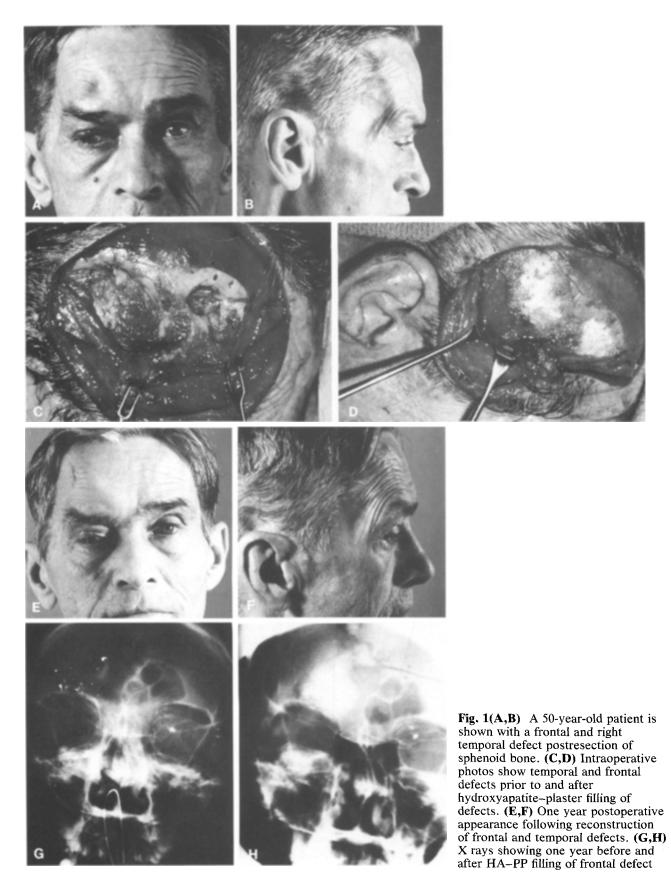

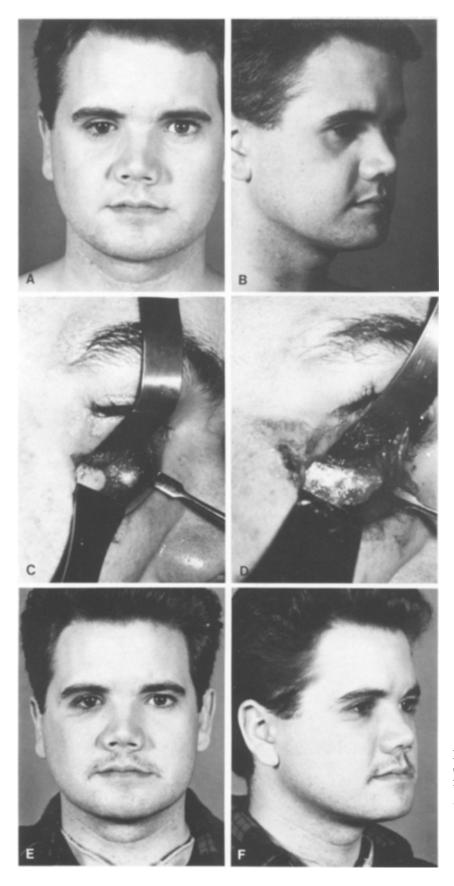

Fig. 2(A,B) Preoperative appearance of a 28-year-old with depressed fracture of the right zygoma sustained six months previously. (C) Intraoperative photos showing depressed zygomatic ridge. (D) The defect is shown reconstructed with HA-PP. (E,F) Six months following reconstruction of the right zygoma

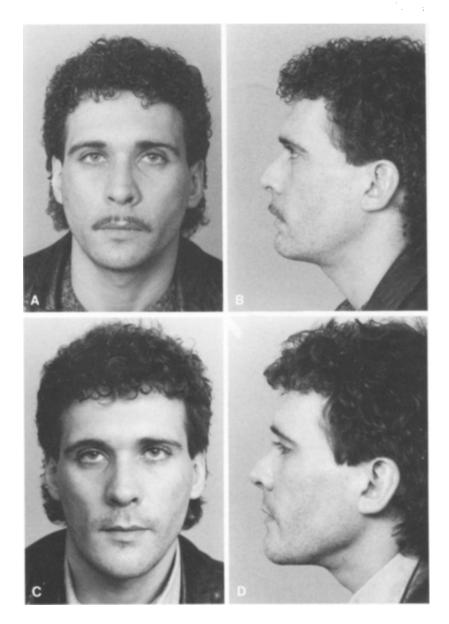

Fig. 3(A,B) Preoperative photos of a 28-year-old male with micrognathia. (C,D) One month postaugmentation of the chin with HA-PP

healed. There was no evidence of reaction, infection, or displacement of the implanted material and the cosmetic effect was excellent. New bone growth was evident in the defects. There was more extensive bone formation in the group of cats that received the porous HA–PP compound. Histological examination of 40-mm-thick sections with a Merz-Schenk reticle at 160X magnification with a Leitz Dialux microscope was performed.

From these studies we found that as early as one month there was evidence of a large number of osteoblasts and osteoid material around the porous particles in addition to fibrous material. After three months there was a decrease in the fibrous material and a moderate amount of new bone was present. This bone formation continued during the entire 12month period by which time there was approximately 70% bone and 30% fibrous tissue. There was no evidence of acute or chronic inflammation.

# **Clinical Studies**

## Methods

The material used to fill the defects was Interpore 200 in the particulate form combined with PP. Interpore 200 is made by converting the calcium car-

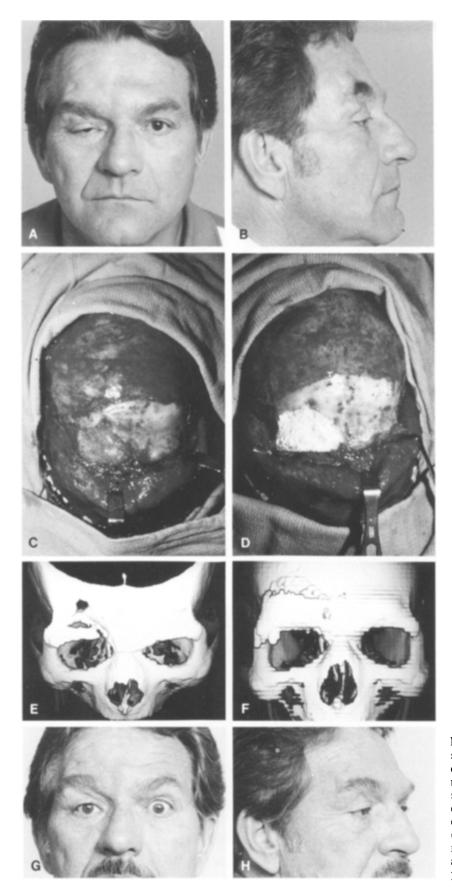

Fig. 4(A,B) A 50-year-old patient is seen with a marked post-traumatic deformity of right frontal orbital region. (C) Intraoperative photos show the large frontal defect. (D) The defect is shown in its newly constructed contour utilizing HA-PP. (E,F) Pre- and postoperative radiographs showing frontal defect and postreconstruction. (G,H) One year following reconstruction

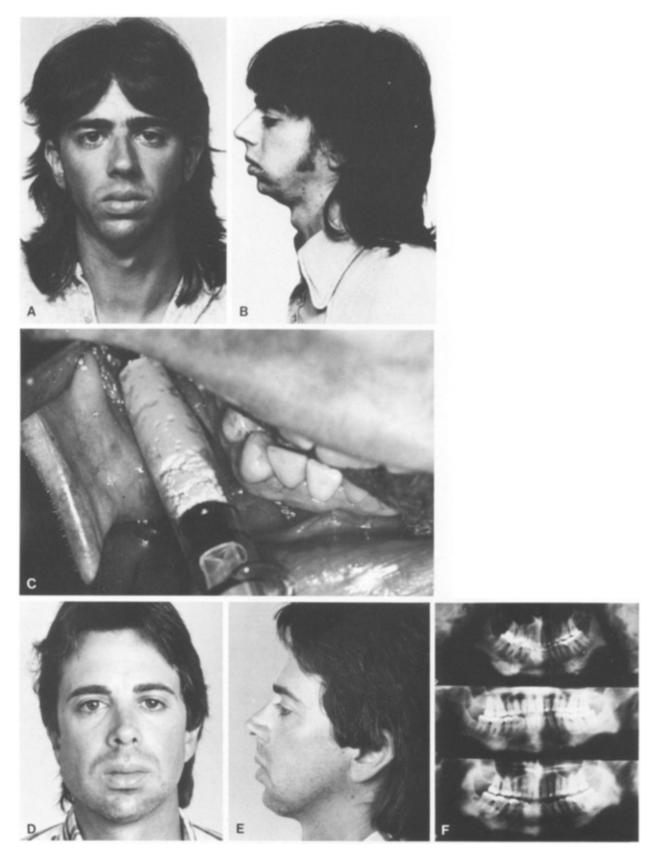

**Fig. 5(A,B)** This 22-year-old patient is shown with micrognathia and hypoplasia of mandible. **(C)** Multiple HA-PP inserts were used as shown in this intraoral view. **(D,E)** Seven years after having had multiple intraoral HA-PP implants. **(F)** Radiographs are shown over a three-year period showing gradual building of mandibular defects

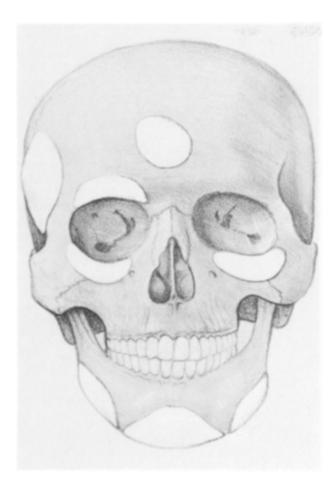

**Fig. 6.** The multiple sites of the craniofacial areas that have been reconstructed with HA-PP are illustrated

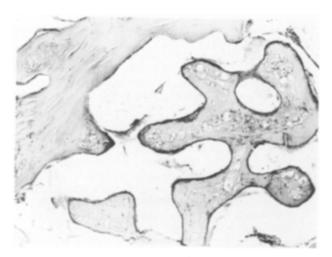

Fig. 7. A left temporal bone biopsy from a previous HA–PP augmentation at 9 months;  $100 \times$  photomicrograph demonstrating mature trabecular bone

bonate exoskeleton of the marine coral Poritidae porites to HA with a nominal pore size of 200  $\mu$ m by a hydrothermal exchange reaction [20, 26]. Plaster of Paris is produced by heating gypsum (CaSO<sub>4</sub> · 2H<sub>2</sub>O) so that it looses 75% of its water and becomes a hemihydrate of calcium sulfate. It is easily sterilized by dry heat at 120°C for 4 h. Both clinical and investigational use of PP as a substitute for bone has been reported previously [1, 3, 5, 14–16, 22].

In our series the HA and PP are combined in the approximate ratio of 2:1 or 1:1. Prior to mixing the HA particles and PP, sterilization was carried out using dry heat at 120°C for 4 h. The relative amounts used were 3.5 g of HA particles, 1.5 g of medical grade USG PP powder, and 0.5-1.2 mL of distilled water depending upon the pliability desired. The HA-PP compound was mixed rapidly within 3-5 min, applied with a spatula or a 5-mL syringe, and was suitably contoured. The operative areas were closed in layers as were the oral defects. Antibiotics (first-generation cephalosporins) were given at the time of surgery and for 96 h postoperatively.

# Results

A total of 24 patients over a period of seven years have had aesthetic and reconstructive procedures carried out in the skull and facial area. Traumatic and surgical defects of the skull, frontal bones, zygoma, nose, and mandibular defects were reconstructed. The surgical results are shown in Figures 1–6. Use of the HA–PP implants resulted in an improved aesthetic appearance.

#### Advantages

The combination of HA-PP and water creates a pliable mass that is moldable for approximately 3-5 min which allows for excellent contouring to fill the defects. The PP prevents the migration of the particulate HA from the implant site. The gradual resorption of the PP over a period of weeks or months coincides with the ingrowth of fibroblasts and osteoblastic activity resulting in the formation of new bone (Fig. 7). Minimal resorption of the HA-PP compound occurs (1-2%); this is replaced by new bone formation. There is a very low incidence of infection or inflammatory reaction.

### Disadvantages

Five patients were noted to have serous effusion. Therefore, closed suction drainage of the operative area is used for 48–72 hours. One patient had to have a portion of the implant removed because of persistent drainage and partial exposure. Insufficient augmentation of the defect occurred in our earlier patients but this has been rectified with experience.

## Comments

The use of HA–PP, which is osteoconductive when placed next to bone, appears to be most practical in nonstress-bearing areas such as described in our series. The bone morphogenetic osteoinductive protein (BMP-2), as described recently [6, 24, 25, 31], should be considered for incorporation with the HA–PP plaster to form a biomaterial that would yield the most rapid bone formation, particularly in stress-bearing areas.

# Summary

The combination of HA and PP offers a suitable substitute for reconstructing craniofacial defects. The desirable features include the ability to readily contour the material to all defects, bicompatibility with neglibible resorption, and ease of sterilization. The material is useful for both aesthetic as well as major reconstructive procedures of the bony areas of the face.

## References

- 1. Alderman NE: Sterile plaster of Paris as an implant in the infrabony environment: a preliminary study. J. Periodontol **40**:11, 1969
- Alexander H, Parsons JR, Ricci JL, Bajpai PK, Weiss AB: Calcium-based ceramics and composites in bone reconstruction. Crit Rev Biocompat 4:43, 1987
- 3. Beeson WH: Plaster of Paris as an alloplastic implant in the frontal sinus. Arch Otolaryngol **107:**664, 1981
- 4. Bucholz RW, Carlton A, Holmes R: Interporous hydroxyapatite as a bone graft substitute in tibial plateau fractures. Clin Ortho **240:**53, 1989
- 5. Coetzee AS: Regeneration of bone in the presence of calcium sulfate. Arch Otolaryngol **106:**405, 1980
- Constantino PD, Friedman CD, Jones K, Chow L, Sisson GA: Experimental hydroxyapatite cement cranioplasty. Plast Reconstr Surg 90:174, 1992
- Damien CJ, Parsons JR, Benedict JJ, Weisman DS: Investigation of a hydroxyapatite and calcium sulfate composite supplemented with an osteoinductive factor. J Biomed Mater Res 24:639, 1990
- 8. Dreesman H: Ueber Knochenplombierung. Beitr Klin Chir 9:804, 1892
- 9. Ducheyne P: Introduction. Ann NY Acad Sci **523:1**, 1988
- Holmes R, Mooney V, Bucholz R, Tencer A: A coralline hydroxyapatite bone graft substitute. Clin Ortho 188:252, 1984
- 11. Holmes RE: Bone regeneration within a coralline hydroxyapatite implant. Plast Reconstr Surg 63:626, 1979
- Holmes R, Hagler H: Porous hydroxyapatite as a bone graft substitute in maxillary augmentation. J Cranio-Maxillofacial Surg 16:199, 1988
- 13. Matukas VJ, Clanton JT, Langford KH, Aronin PA:

Hydroxylapatite: an adjunct to cranial bone grafting. J Neurosurg **69:**514, 1988

- McKee JC, Bailey BJ: Calcium sulfate as a mandibular implant. Otolaryngol Head Neck Surg 92:277, 1984
- Parsons JR, Ricci JL, Alexander H, Bajpai PK: Osteoconductive composite grouts for orthopedic use. Ann NY Acad Sci 523:190, 1988
- Peltier L: The use of plaster of Paris to fill defects in bone. Clin Ortho 21:1, 1961
- 17. Rawlings CE, Wilkins RH, Hanker JS, Georgiade NG, Harrelson JM: Evaluation in cats of a new material for cranioplasty: A composite of plaster of Paris and hydroxyapatite. J Neurosurg **69**:269, 1988
- 18. Renoov W, Hoogendoorn A, Visser W, Lentferink R, Schmitz M, Van Ieperen H, Oldenburg S, Janssen W, Akkermans L, Wittebol P: Bioresorption of ceramic strontium-85-labeled calcium phosphate implants in dog femora: a pilot study to quantitate bioresorption of ceramic implants of hydroxyapatite and tricalcium orthophosphate. Clin Ortho 197:272, 1985
- Ricci JL, Alexander H, Parsons JR, Salisbury R, Bajpai PK: Biomedical Engineering V, Proceedings of the Fifth Southern Biomedical Engineering Conference. New York: Pergamon Press, 1986, p 469
- Roy DM, Linnehan SK: Hydroxyapatite formed from coral skeletal carbonate by hydrothermal exchange. Nature 247:220, 1974
- Salyer K, Holmes R, Johns D: Replamineform porous hydroxyapatite as bone substitute in craniofacial reconstruction. J Dent Res 56:B178, 1977
- 22. Shaffer CD, App GR: The use of plaster of Paris in treating infrabony periodontal defects in humans. J Periodontol **42:**685, 1971
- 23. Tencer AF, Woodard PL, Swenson J: Mechanical and bone ingrowth properties of a polymer-coated, porous, synthetic coralline hydroxyapatite bone graft material. Ann NY Acad Sci **523:**157, 1988
- 24. Toriumi DM, Kotler HS, Luxenberg DP, Holtrop ME, Wang EA: Mandibular reconstruction with a recombinant bone-inducing factor. Arch Otolaryngol Head Neck Surg 117:1101, 1991
- 25. Wang EA, Rosen V, D'Alessandro JS, Bauduy M, Cordes P, Harada T, Israel DL, Hewick RM, Kerns KM et al: Recombinant human bone morphogenetic protein induces bone formation. Proc Natl Acad Sci 87:2220, 1990
- Weber JN, White EW: Carbonate minerals as precursors of new ceramic, metal, and polymer materials for biomedical applications. Miner Sci Eng 5:151, 1973
- 27. White RA, Weber JN, White EW: Replamineform. A new process for preparing porous ceramic metal and polymer prosthetic materials. Science **176**:922, 1972
- White E, Shors E: Biomaterial aspects of Interpore-200 porous hydroxyapatite. Dent Clin N Am 30:49, 1986
- White EW, Weber JN, Roy DM et al: Replamineform porous biomaterials for hard tissue implant applications. J Biomed Mater Res Symp 6:23, 1975
- Wozney JM, Rosen V, Celeste AJ, Mitsock LM, Whitters M, Kriz RW, Hewick RM, Wang EA: Novel regulation of bone formation: Molecular clones and activities. Science 242:1528, 1988
- Zide MF, Kent JN, Machado L: Hydroxyapatite cranioplasty directly over dura. J Oral Maxillofac Surg 45:481, 1987